













TAB: XII



Tab XI

Fig. 1



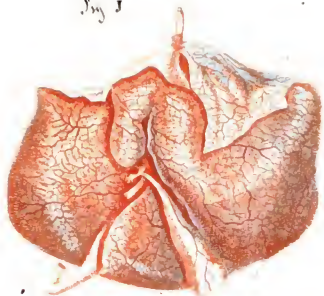

2



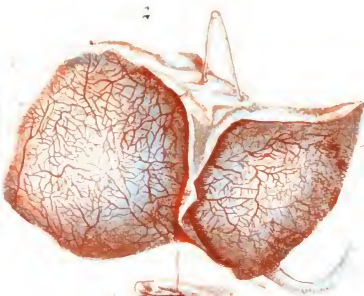

3



4

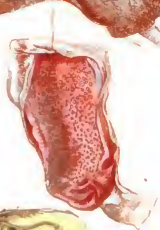

5





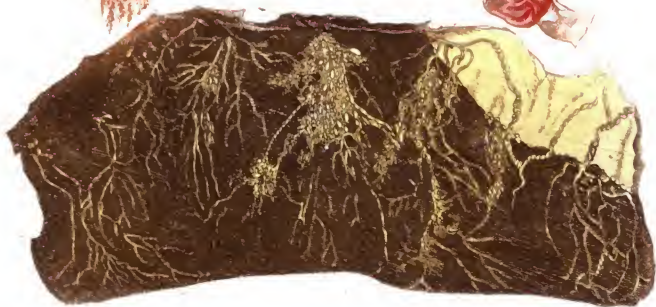

*Fig. 1*



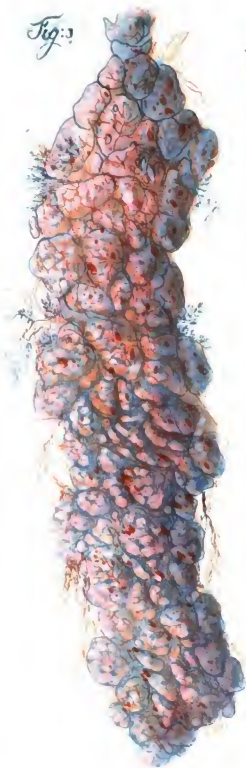

*Fig. 2*



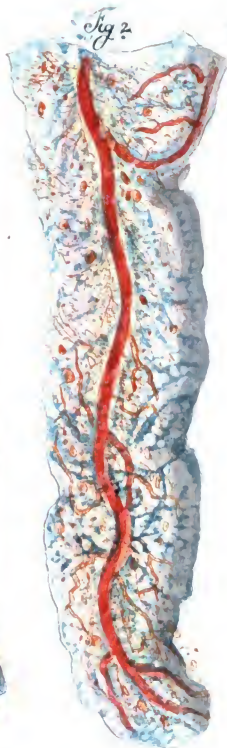

**Tab. IX**



TAB. VIII.

J



4

2



3





T<sub>6</sub>

Fig. J





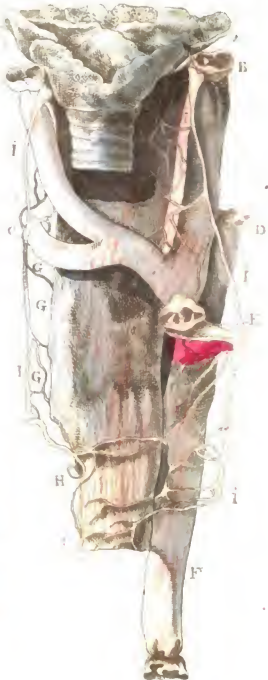

TAB. VI.





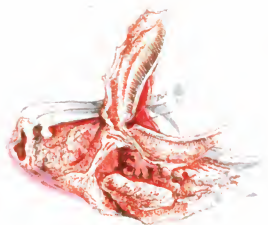

TAB. V.





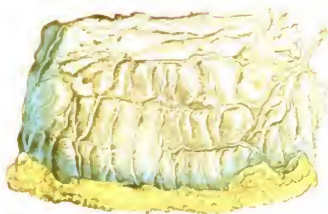

Tab. IV



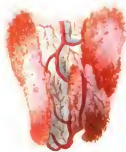

Tan. III.







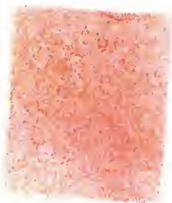

TAB. II.





TAB. I.



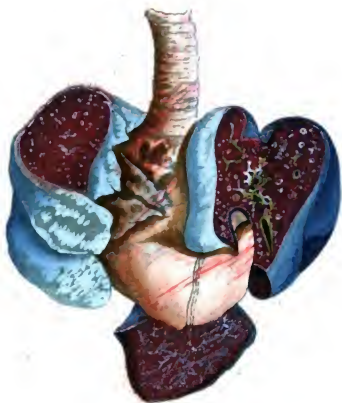

*J. H. Wilson fecit*

*J. C. De Bruijn fecit*

# FASCICULUS ALTER.

## QUI CONTINETUR DAB. TABULIS.

*Quarta*, *Thymus* in *capite* in *Agate* presentis.

*Quinta*, *Thymus* in *capite* in *Agate* presentis.

*Sexta*, *Thymus* in *capite* in *Agate* presentis.

*Septima*, *Thymus* in *capite* in *Agate* presentis.

*Octava*, *Thymus* in *capite* in *Agate* presentis.

*Nonata*, *Thymus* in *capite* in *Agate* presentis.

*Decima*.

J. BLEULAND,  
ICONES ANATOMICO-PHYSIOLOGICAE  
PARTIUM CORPORIS HUMANI ET ANIMALIUM,  
QUAE IN DESCRIPTIONE  
MUSEI ACADEMIAE RHENO-TRAJECTINAE  
INVENIUNTUR.

---

FASCICULUS PRIMUS  
QUO CONTINENTUR SEX TABULAE, QUARUM

*Prima* cor cum plexu arteriarum et venarum nati ob oculos ponit.

*Secunda* portionem pulmonis hominis adulti integram repraesentat.

*Tertia* continet quatuor figuras, quarum prima pericranii partem, altera durae meningis, tertia pleurae et quarta peritonei vascula minima conspicienda praebet.

*Quarta* tabula placentae matris et cerebri structuram vasculofam quinque iconibus illustrat.

*Quinta* vasa cellulosaefae telae organicam structuram demonstrat tribus figuris, huic coniuncto corymbis satisfaciunt.

*Sexta* tandem viarum, per quas lacrymae fluunt, et organi olfactus naturam, duabus figuris nitidissimis praebet spectandam.



Tab.XXIV



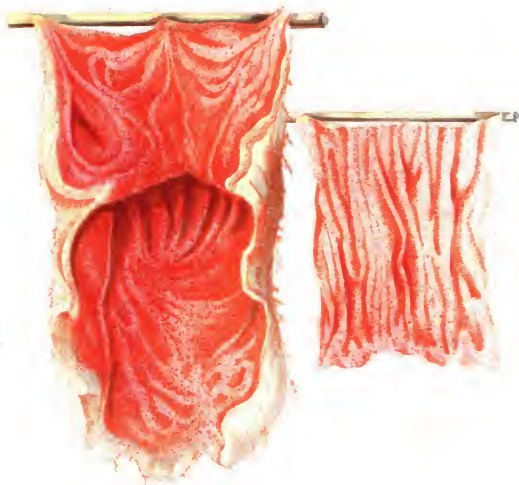

Tab.XXIII



Tab.XXII





Tab.XXI.





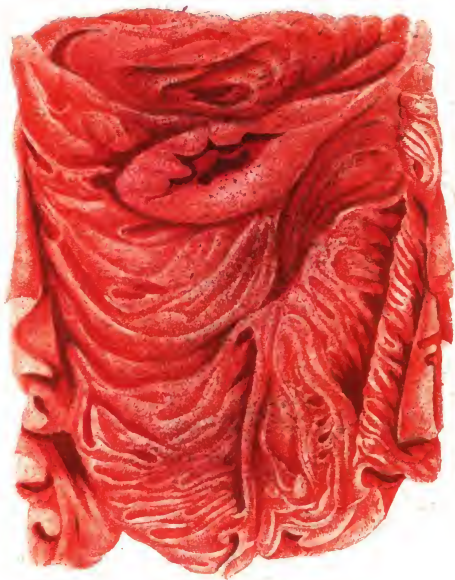

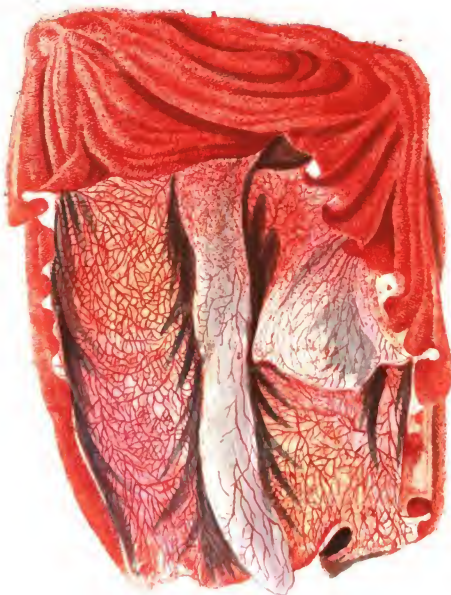

Tab·XIX





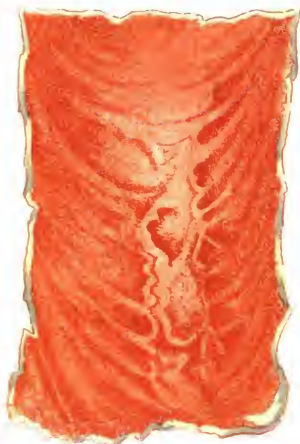

Tat. XVIII





TabXVII





TabXVI



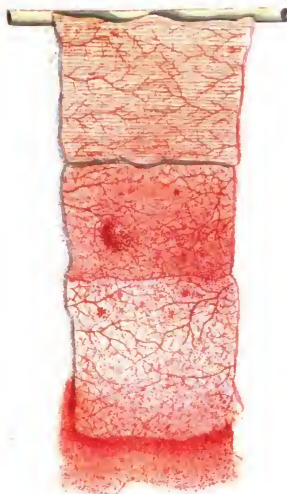

Tab.V



TabXIII





TabXII







Tab. XII



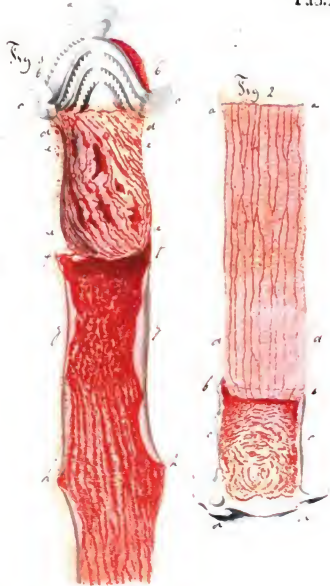

Tab. XI



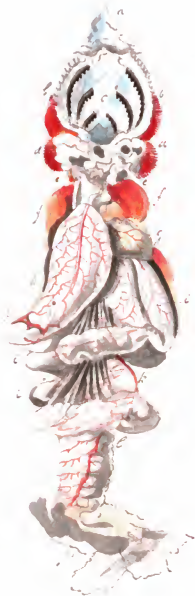

Tab. X



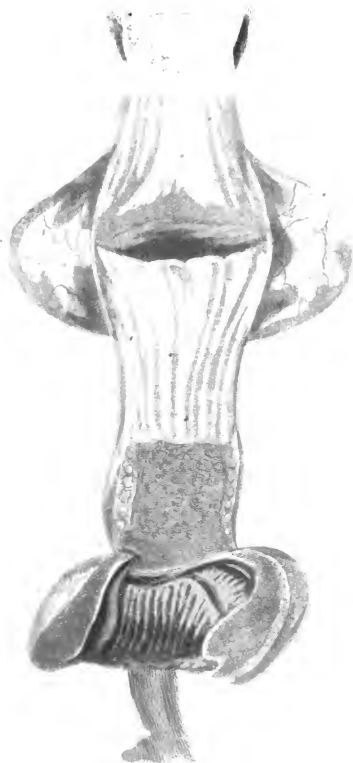

1870

Tab.IX







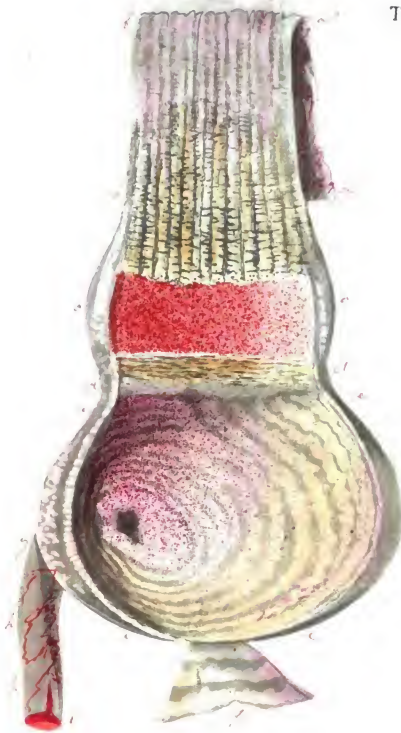

Tab.VIII





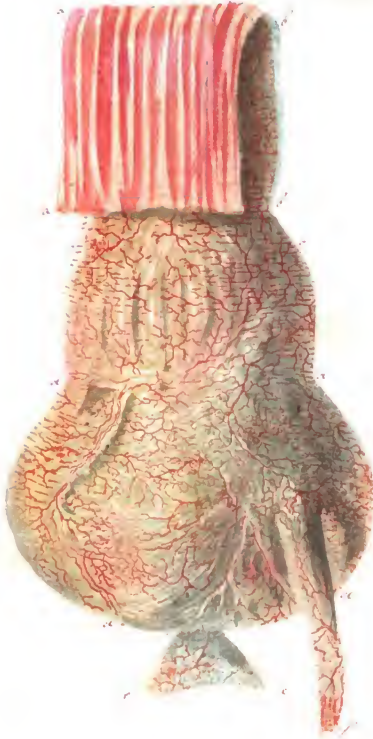

Tab.VII



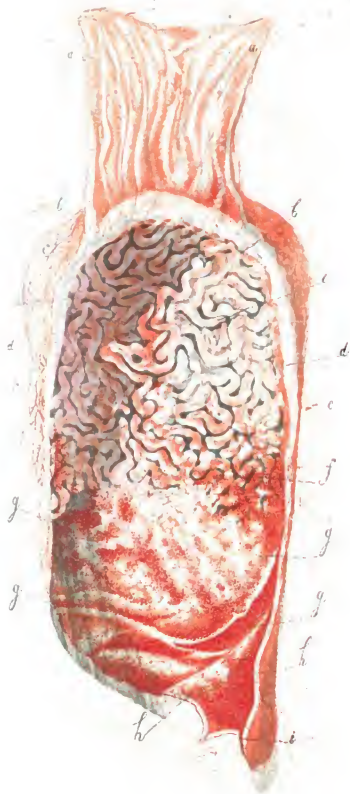

Tab.VI





Tab.V



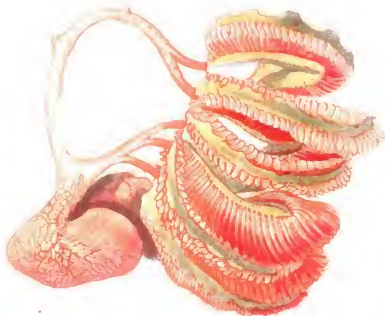

Tab.IV



Tab III

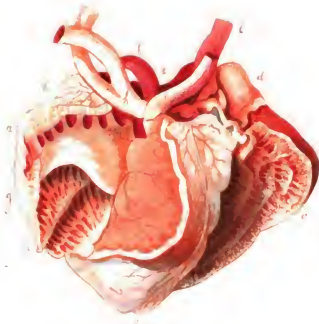

Tab II





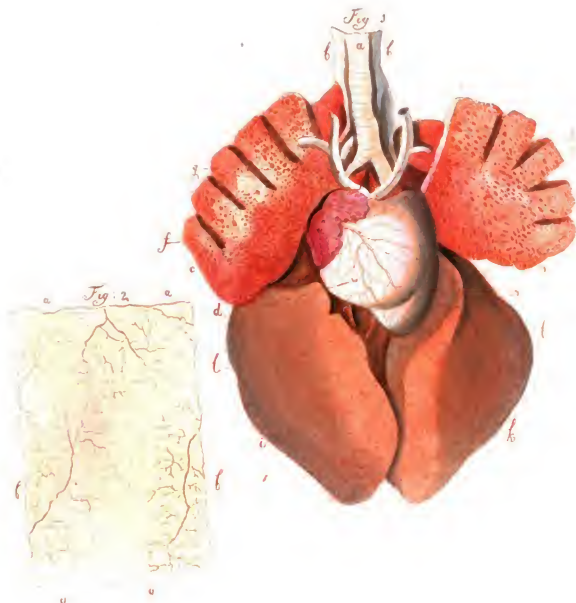

Tab I





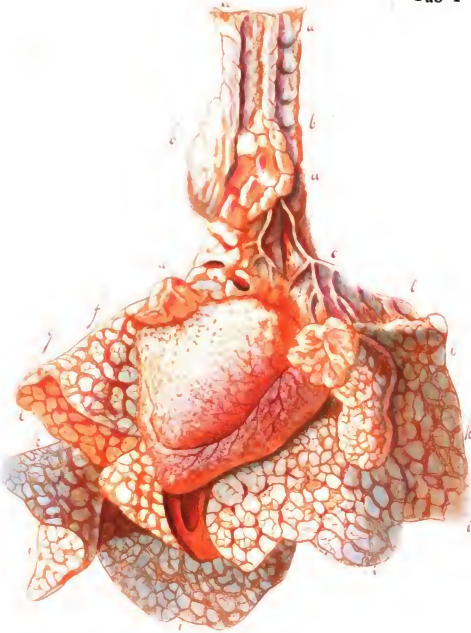

[illegible]





236  
J. BLEULAND

ICONES ANATOMICO-PHYSIOLOGICAE

PARTIUM, AD ANATOMIAM ANIMALIUM PER-  
TINENTIUM, QUAE IN DESCRIPTIONE

MUSEI ACADEMIAE RHENO-TRAJECTINAE

INVENIUNTUR.

---

FASCICULUS PRIMUS,

QUO CONTINENTUR SEX TABULAE:

*Prima*, Cor et Pulmones vituli.

*Secunda*, Cor et Pulmones Gallinae.

*Tercia*, Interni structura Caviti Antri.

*Quarta*, Cor et Pulmones Mus.

*Quinta*, Cor et Branchiae Martis Ranae.

*Sexta*, Structura interna Pleurae Brachialis Ranae.



Fig 1  
a

Tab. XXXVI.

*Tab* XXXV.

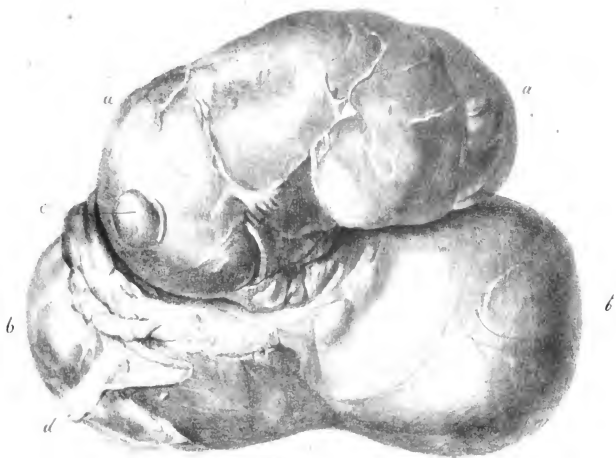

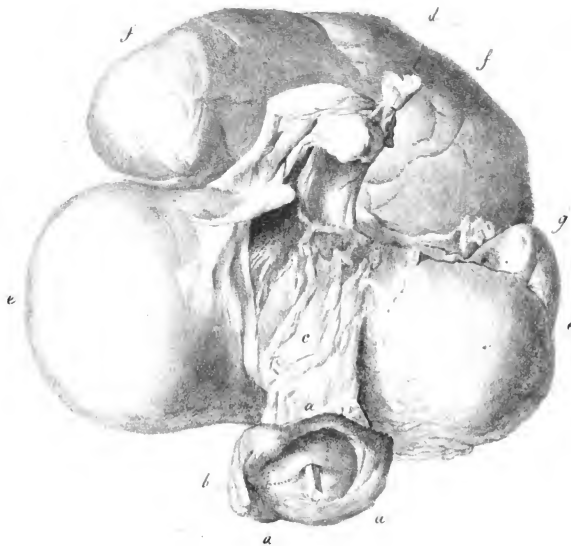

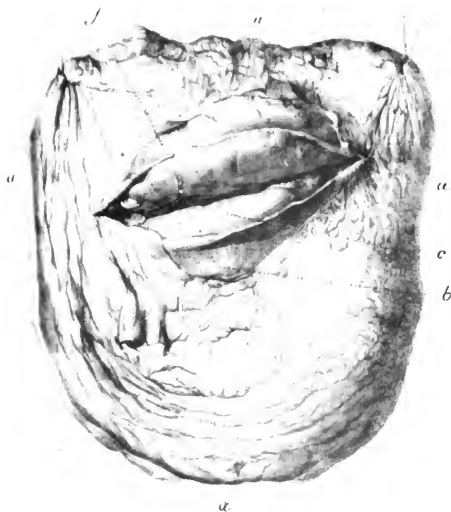

*Fig. 1*



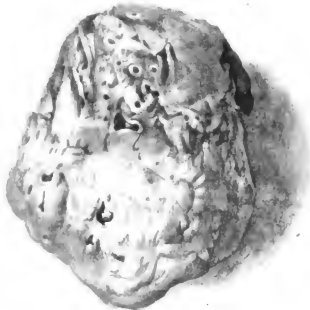

2.



3.





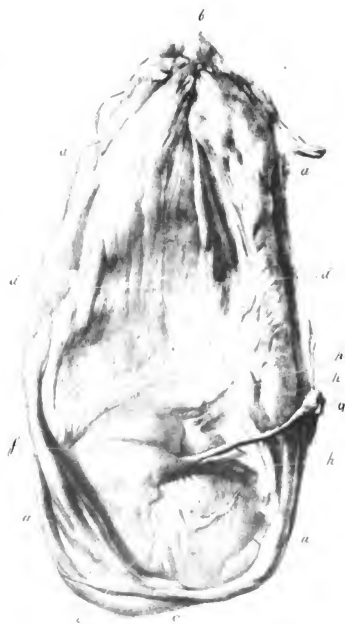

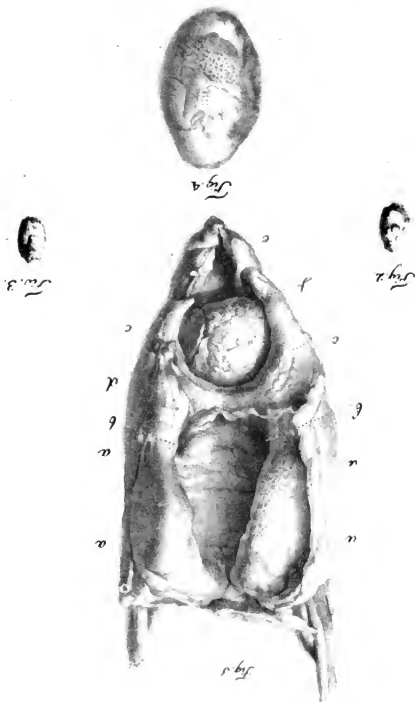

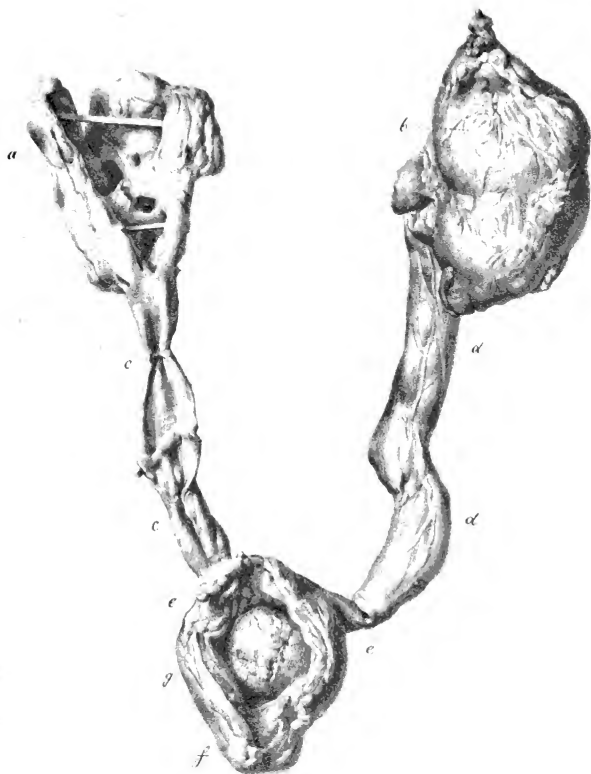

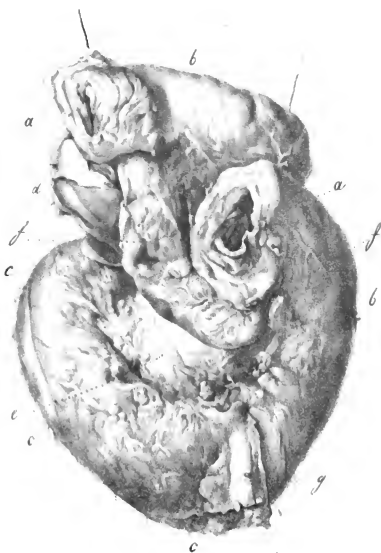

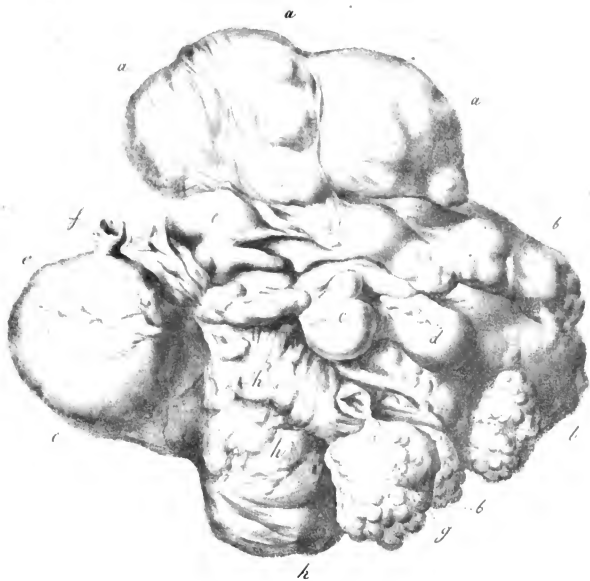

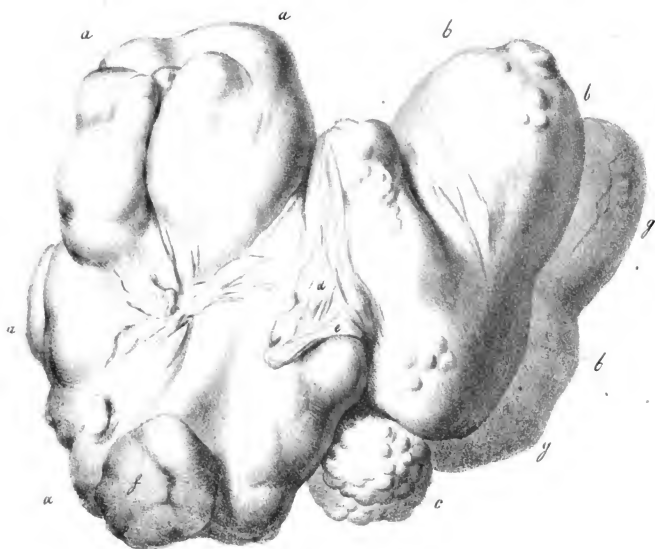

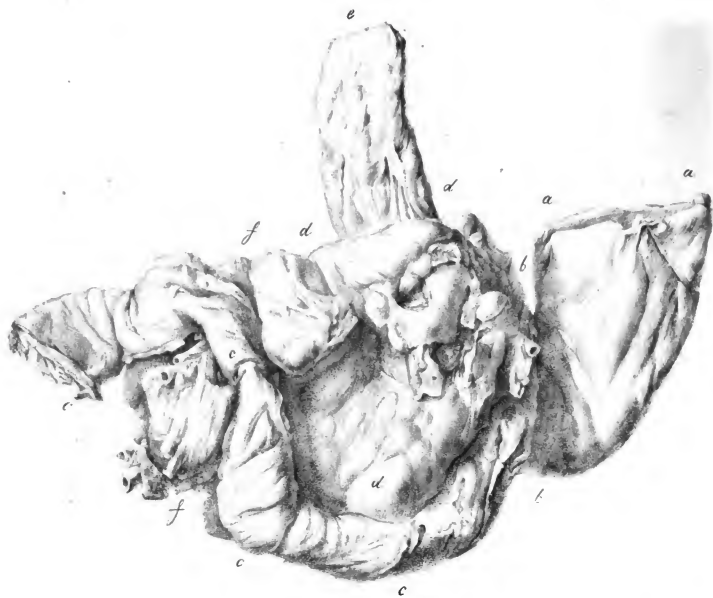

Fig. 1



Fig. 2

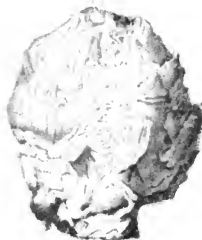

Fig. 3





Fig. 2



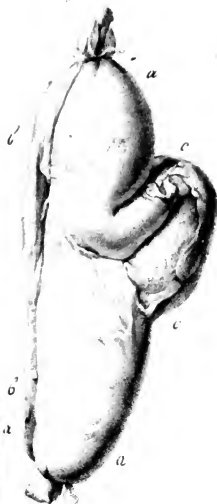

Fig. 1

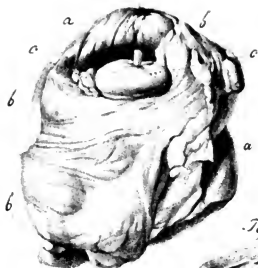

Fig. 3



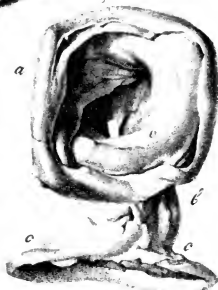

Fig 2



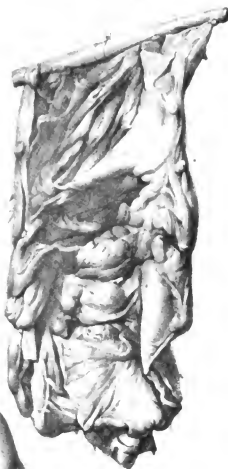

Fig 3



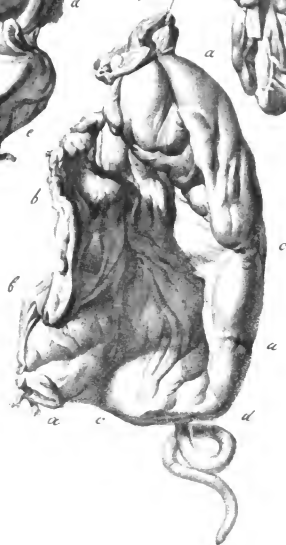

Fig 1









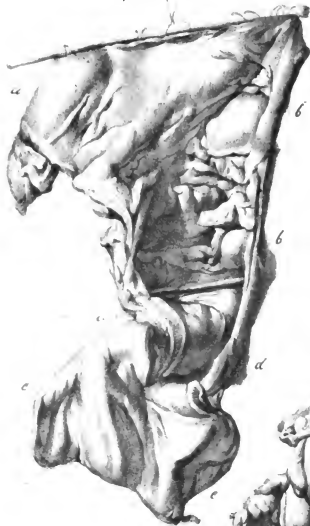

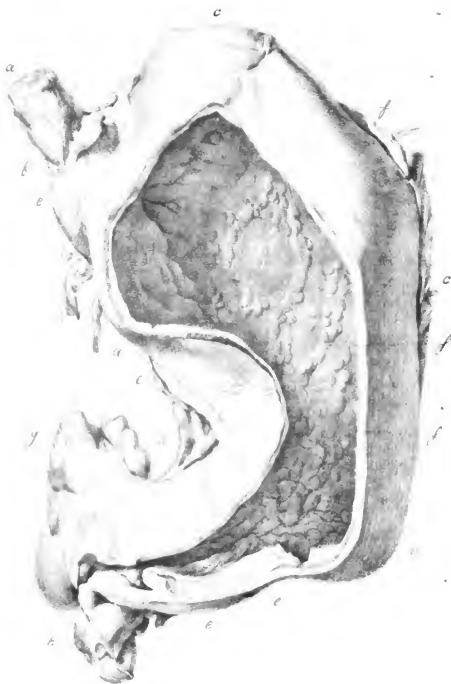

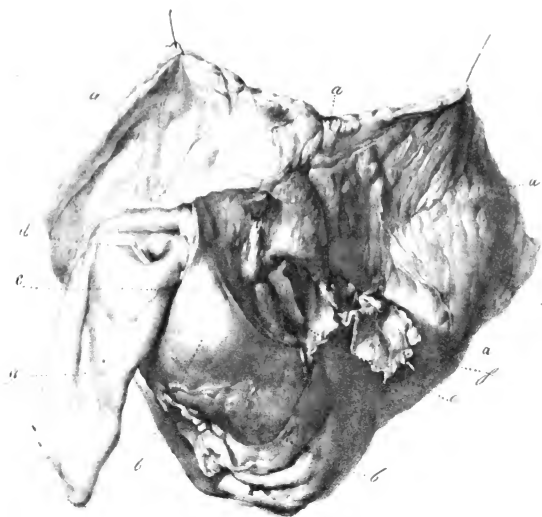

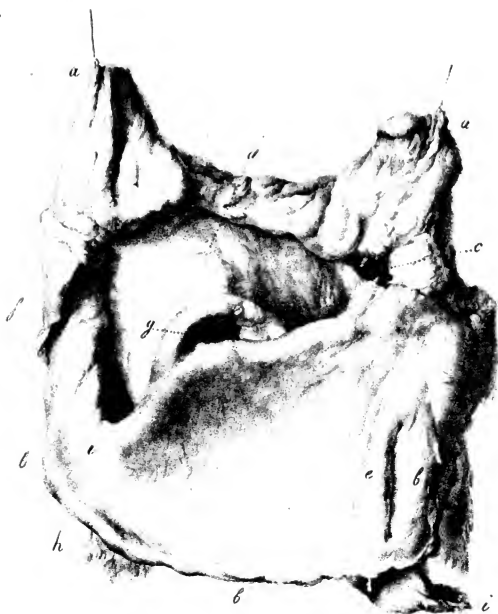

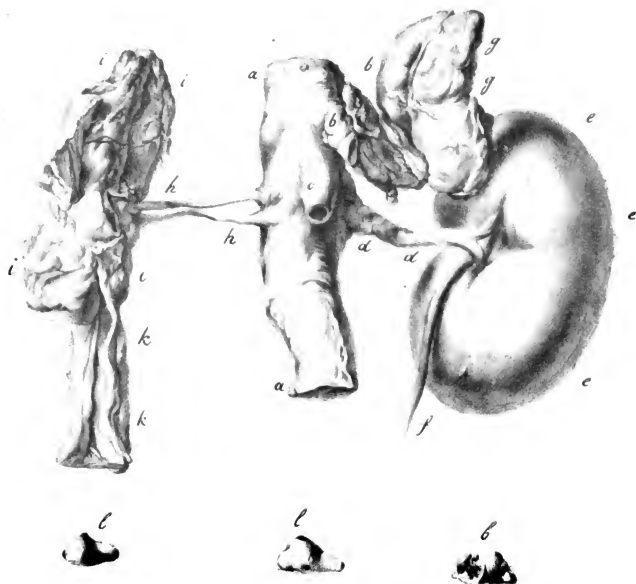

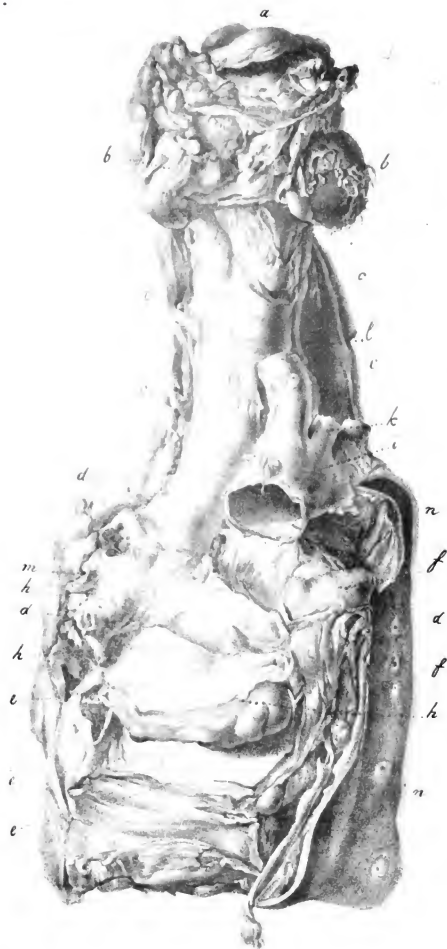

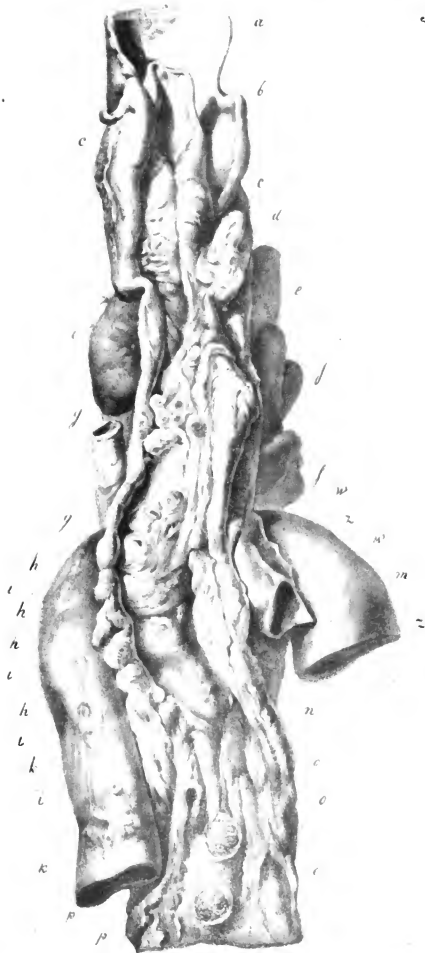

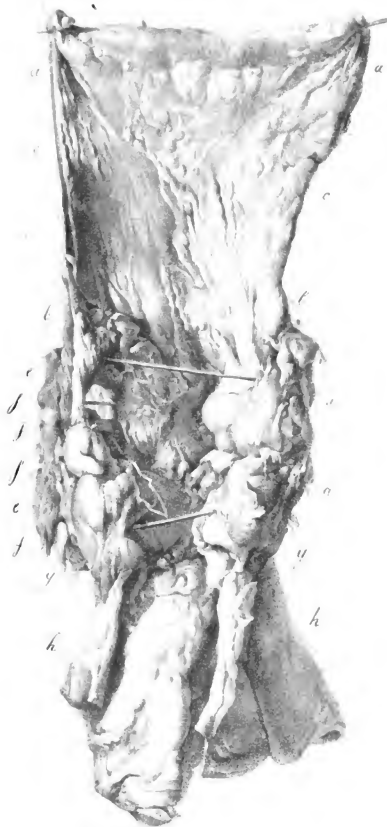

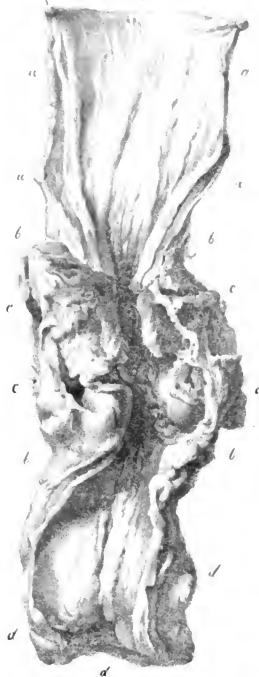

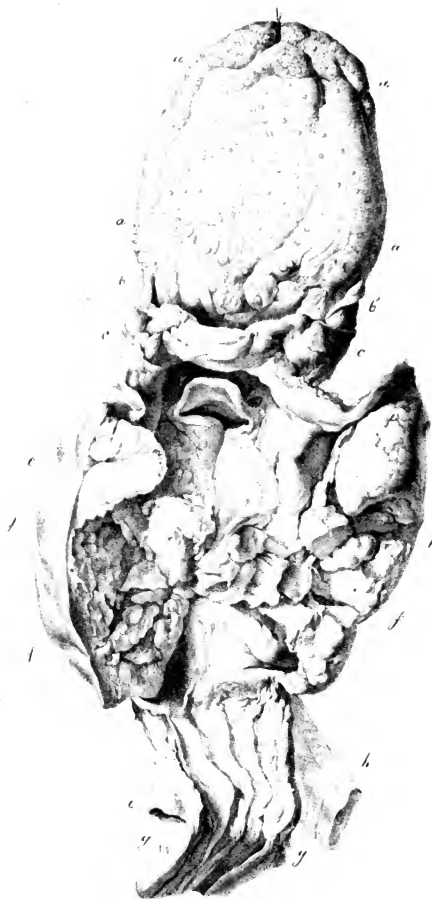

*Taf. .X.*





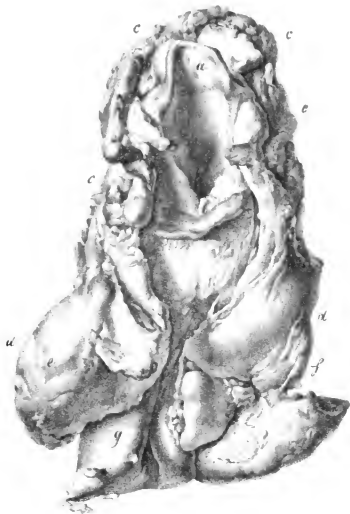

*Tub. IX.*







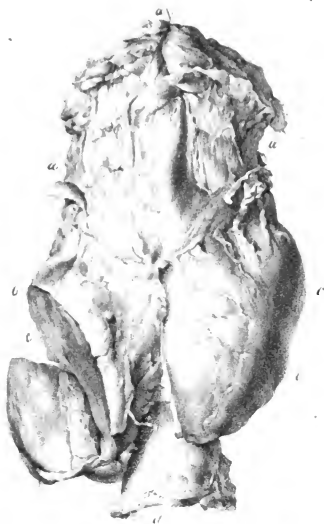

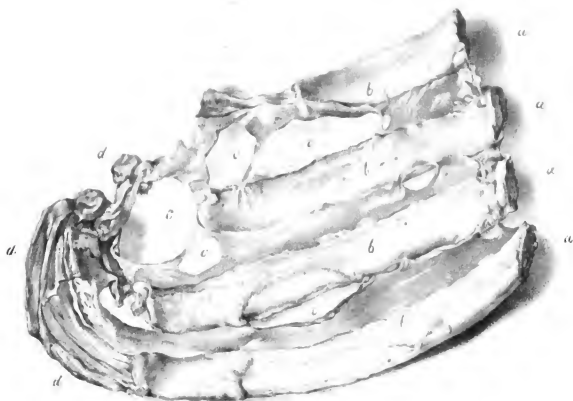

Fig 3



Fig 2

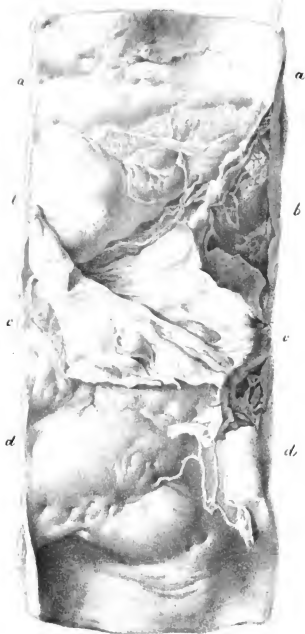

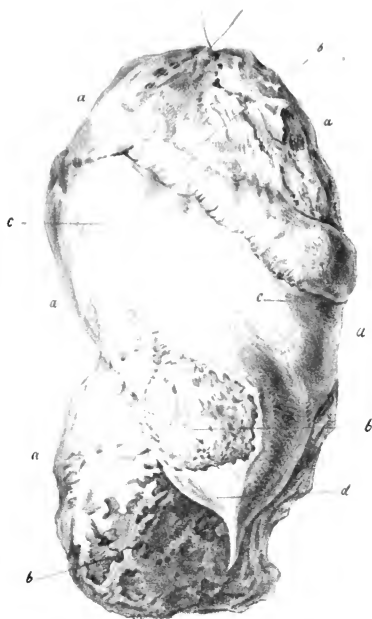

V.



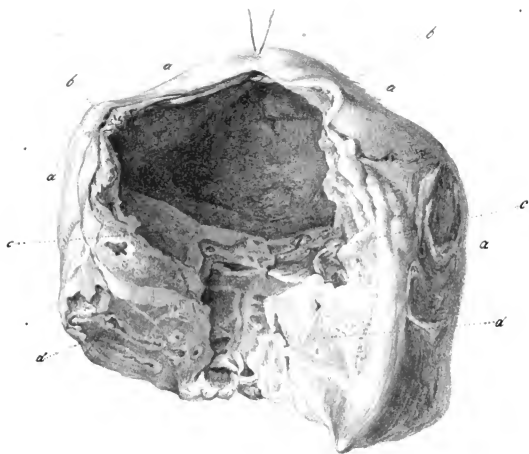

Tab. IV.



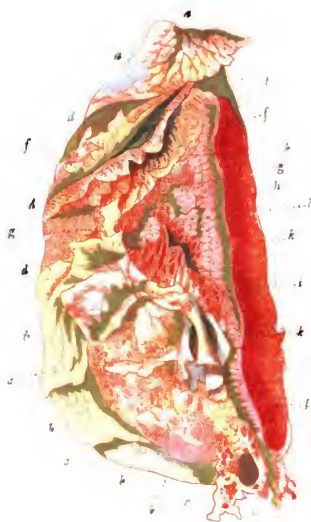

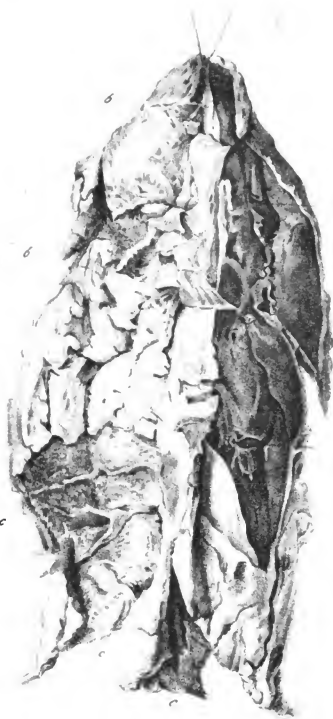

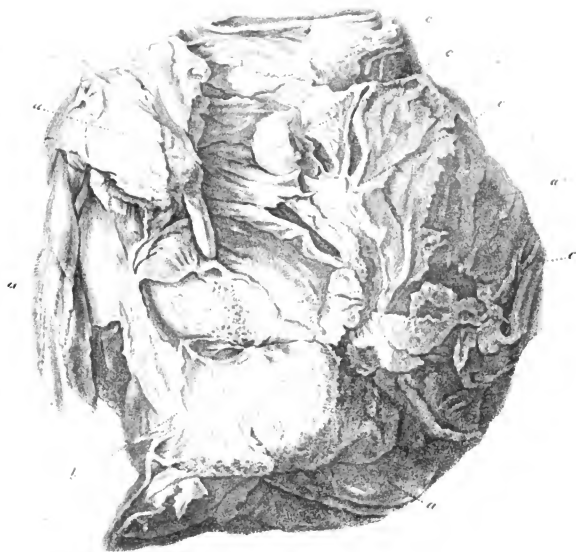

# THE HISTORY OF

THE CITY OF BOSTON

FROM THE FIRST SETTLEMENT

TO THE PRESENT TIME

BY

JOSEPH NEASE

OF THE CITY OF BOSTON

IN TWO VOLUMES

BOSTON: PUBLISHED BY

JOSEPH NEASE, AT THE

PRINTING OFFICE OF

JOSEPH NEASE, NO. 10, NASSAU ST.

BOSTON: 1847.

J. BLEULAND

ICONES ANATOMICO-PATHOLOGICAE

PARTIUM CORPORIS HUMANI,

QUAE IN DESCRIPTIONE

MUSEI ACADEMIAE RHENO-TRAJECTINAE

INVENIUNTUR.

---

FASCICULUS PRIMUS,

QUO CONTINEANTUR SEX TABULAE, QUARUM

Prima Caput et Palatum inferius, secundum la. auctoris Expressio fidelis.

Secunda Eadem partem de palato inferius expressio.

Tertia Pharynx, oesophagus, larynx, trachea, bronchia, aëthiops, et alia, pro  
Anatomia expressio.

Quarta Pulmo, peripneumonia, aëthiops, et alia, pro  
Anatomia expressio.

Quinta Venter, Mesenteria, hepatis, et alia.

Sexta Cholecystis, Pancreas, et alia, peripneumonia, et alia, pro  
Anatomia expressio.





med. 615.

4



UNIVERSITEITSBIBLIOTHEEK GENT



900000102



